## Journal of Dermatological Research

Online Submissions: http://www.ghrnet.org/index./jdr/ doi:10.17554/j.issn.2413-8223.2016.01.15 J. of Dermatological Res. 2016 September; 1(3): 51-56 ISSN 2413-8223

REVIEW

# Phytophotodermatitis: A Review of Its Clinical and Pathogenic Aspects

Hiram Larangeira de Almeida Junior, Débora Sarzi Sartori, Valéria Magalhães Jorge, Nara Moreira Rocha, Luis Antonio Suita de Castro

Hiram Larangeira de Almeida Junior, Associate Professor of Dermatology, Federal and catholic University of Pelotas, Brazil

Débora Sarzi Sartori, Resident in Internal Medicine, Federal University of Pelotas, Brazil

Valéria Magalhães Jorge, Assistant Professor of Pathology, Federal University of Pelotas, Brazil

Nara Moreira Rocha, Laboratory for Electron Microscopy, EM-BRAPA-CPA-CT, Pelotas, Brazil

Luis Antonio Suita de Castro, Laboratory for Electron Microscopy, EMBRAPA-CPA-CT, Pelotas, Brazil

Correspondence to: Hiram Larangeira de Almeida Junior, Associate Professor of Dermatology, Federal and catholic University of Pelotas, Brazil.

Email: hiramalmeidajr@hotmail.com Received: April 17, 2016 Revised: June 29, 2016 Accepted: July 2, 2016 Published online: Septmber 18, 2016

## ABSTRACT

Phytodermatoses are diseases caused by the contact of human beings with plants. Phytophotodermatitis is a phototoxic reaction entirely independent from the immune system. This reaction occurs when the skin is exposed to photosensitizer substances and to ultraviolet radiation, different from the photoalergic reactions, in which there is an immunologic component. Phytophotodermatitis has a wide range of clinical presentations, the hands are the most common localisation. The Tahiti lemon is the most common cause in Brazil. Experimental researches in animals showed that after 24 hours there are histological changes, characterized by vacuolization and keratinocyte necrosis, which evolves to blister formation after 48 hours, when clinically erythema and blisters could be seen. The initial lesion occurs in the cell membrane and in the desmosomes.

**Key words:** Phytophotodermatitis; Transmission electron microscopy; Experimental models

© 2016 The Authors. Published by ACT Publishing Group Ltd.

de Almeida Junior HL, Sartori DS, Jorge VM, Rocha NM, de Castro LAS. Phytophotodermatitis: A Review of Its Clinical and Pathogenic Aspects. *Journal of Dermatological Research* 2016; 1(3): 51-56 Available from: URL: http://www.ghrnet.org/index.php/jdr/article/ view/1759

## INTRODUCTION

Phytodermatoses are diseases caused by the contact of human beings with plants, whether in professional or leisure activities, and even in their therapeutic use<sup>[14]</sup>.

Many different types of plant dermatitis have been recognized: mechanic by direct contact with the cactus thorns; pharmacological caused by active substances, such as the classic nettle; primary irritant, such as the euphorbia, with its irritant resin; allergic phytodermatitis due to type IV hypersensitivity reaction (mediated by cells), a common example is the resin of the Pistacialentiscus (Mastic); and finally the phytophotodermatitis, the main purpose of this review, which occurs by contact with plants followed by an exposure to sunlight, producing erythema, blisters or hyperpigmentation. This disorder is defined as a phototoxic reaction due to direct effect of light and the photoactive substances, with no immune involvement.

## PHYTOPHOTODERMATITIS

Phytophotodermatitis (PPD) was described for the first time by Klaber who introduced the term 'phytophotodermatitis' in 1942 and identified the natural psoralens in plants and also isolated bercapten (5-methoxypsoralens) of the bergamot essential oil. This study was the first indication that psoralens are photoactive agents<sup>[5]</sup>.

Psoralens, also known as furocoumarins, are naturally occurring or synthetic tricyclic aromatic compounds, deriving from the condensation of a coumarin nucleus with a furan ring<sup>[6]</sup>. They are present in many plants of different families, such as: *Umbelliferae*, *Rutaceae*, *Moraceae* and *Leguminosae*, mainly Tahiti lemons (Figure

1), figs and celery. These natural psoralens have been identified as phytoalexins and are important components of plant defense against fungi and insects<sup>[6]</sup>.

PPD is a phototoxic reaction entirely independent from the immune system. This reaction occurs when the skin is exposed to photosensitizer substances and to ultraviolet radiation, different from the photoalergic reactions, in which there is an immunologic component<sup>[3,4,7,8]</sup>.

When a photon with appropriate wavelength joins a psoralen, it is absorbed, releasing energy, it is not clear if in the form of heat, fluorescence (ability of one compound to react to ultraviolet rays) or phosphorescence (ability of a chemical species to emit light), forming what is called a photo-product.

PPD has being described in many countries such as the United States, Canada, Germany, United Kingdom, Italy, Holland, Dinamarca, Belgium, Spain, Greece, Turkey, Israel, Singapore and Korea.

Most of these publications focus on the clinical diagnosis, with the hands being the most common site due to the manipulation of plants (Figure 2). In South Brazil the Tahitian lemons are the most common cause of photoxic reaction. PPD has a wide range of clinical presentations<sup>[9-23]</sup> may appear as a "bizarre burns" (Figure 3a) that are sometimes mistaken for child abuse<sup>[9]</sup> or for lymphangitis<sup>[19]</sup>, due to its red streaks (Figure 3b).

Severe burns caused by the ficus leaves used as 'suntan lotion' were also reported<sup>[24,25]</sup>, a patient exhibited complications such as hemolytic anemia and retinal hemorrhages. There is one report describing PPD in animals<sup>[26]</sup>.

Clinical publications are rare, probably due to the easy diagnosis. There are some review studies<sup>[3,4]</sup>, in which the most common causes attributed to PPD are the citric fruits such as tangerine (Citrus bergania), lime (Citrus limetta), Tahitian lemon (Citrus medica), lemon (Citrus limmonia). Other causes include celery (Apiumgraveolens), carrots (Daucuscarota), garden rue (Rutagraveolens), figs (Ficuscarica), true cinnamom (Cinnammomumzeylanicum), parsley (Petroselinum sativum), breadnut (Brosimumgaudichaudii), cumaru (Amburanacearensis), mountain arnica (Arnica montana), garden angelica (Angélicaoficinallis)<sup>[4]</sup> and mango tree<sup>[3]</sup>.

Similar to some reports from other countries, there is variable etiology, depending on the flora and habits of each region. In South Brazil, the most frequent cause is the Tahiti lemon. During summer months, its occurrence is higher because the sunlight is more intense and there are more outdoor activities.

It is possible to find several clinical patterns of PPD<sup>[27]</sup>, such as linear vesicular lesions known as meadow grass dermatitis (Dermatitis bullosa striata pratensis); lesions in the cervical region by using perfumes with citrus essences, the berlock dermatitis; and the typical PPD that occurs on the back of the hands due to the manipulation of lemons. Acute erythema with blisters (Figure 2) or only a less severe picture with hyperpigmentation can be found on the hands. Sometimes psoralens are applied or splashed in other areas, leading to lesions with atypical configuration (Figure 3A).

Post-inflammatory pigmentation occurs by two mechanisms: (1) pigment incontinence secondary to epidermal necrosis and (2) increase in the number of functional melanocytes and melanosomes, similar to what occurs in PUVA therapy<sup>[28]</sup>.

There are very few information on the histological findings of phototoxic reactions, maybe because the diagnosis is established clinically<sup>[6,29-31]</sup>. Epithelial degeneration was reported in a publication using light microscopy<sup>[10]</sup>.



Figure 1 Cross-section of Tahitian lemon, note the release droplets upon its manipulation (arrow), which contain phototoxic substances.

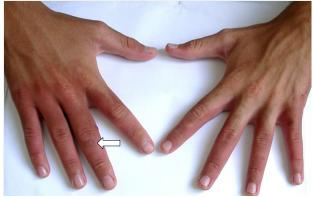

Figure 2 Acute phase. Erythema and blisters (arrow) on the hands in the severe phase of PPD, more intense on the right hand.

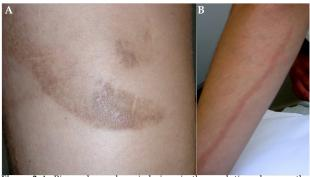

Figure 3 A. Bizarre hyperchromic lesions in the resolution phase on the abdomen, touched by the hands after handling lemons. B. linear lesion simulating lymphangitis.

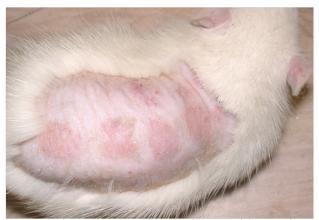

Figure 4 Erythematous areas on the epilated dorsum of the rat 48 hours after being sprayed with Tahiti lemon peel juice.

## EXPERIMENTAL STUDIES ON PPD REPRODUCTION

PPD was experimentally reproduced in some studies: the first was a Brazilian experimental study on humans in the 70s performed with artificial light. In this study only the peel juice of the Tahitian lemon triggered PPD. Biopsies were not performed<sup>[32]</sup>.

In the same decade, another study produced PPD using crushed leaves of Dictamnusalbus and reproduced PPD lesions applying ultra-violet in the subjects. An occlusion time was 30-120 min and even after freezing of the plant material was able to evoke PPD. No histological analyses were performed<sup>[33]</sup>.

Another study on humans was published in 1983 with Heracleum laciniatum. The best long-wave ultraviolet light that produced PPD was identified in the range 315-375 nm, with peak sensitivity at 330-335 nm, therefore, within the ultraviolet A spectrum<sup>[34]</sup>. Subsequently, the same authors identified the flowers and leaves as the best parts to trigger PPD<sup>[35]</sup>.

Several animal models have been used to investigate the phototoxic reactions to medications<sup>[36-40]</sup>.

PPD was experimentally reproduced in rats using sunlight with Tahiti lemon peel juice<sup>[41]</sup> (Figure 1). Very short exposure time (2.5 minutes) was enough to induce it. The light microscopy revealed an epithelial lesion that appeared in 24 hours, however, the erythema was only clinically evident on the dorsum of the animals after 48 hours (Figure 4).

In a another study, with exposure times ranging from 5 to 8 min, a serial histological study on the epidermal changes immediately after induction was performed: after 1, 2, 4, 6, 24, 48 and 72 h, the left half of each rat was used as the control and was only exposed to sunlight; in another area only peel lemon juice was applied<sup>[42]</sup>.

Similarly to the first study, no lesions were detected using light microscopy before 24 hours in areas where PPD was reproduced. At 24 hours, there were no changes in controls exposed to sunlight (Figure 5A) and in the induced PPD keratinocyte necrosis and epidermal vacuolization were visible (Figure 5B). At 48 hours, no significant changes were observed in the controls; there was significant epidermal vacuolization with intra and subepidermal cleavages in induced PPD (Figure 6).These changes were less intense in 72 hours. No clinical or histological lesions were seen on the control side of the rats.

In a third evaluation with an animal model, transmission electron microscopy was used to verify whether this more sensitive method could detect histological changes immediately after the induction, and after 1 to 2 hours i.e. before lesions were detected by a conventional light microscopy<sup>[43]</sup>.

Vacuolization and membrane ruptures were identified (Figure 7).

As in light microscopy there were no changes in the controls (Figure 8A). There were desmosomal lesions characterized by isolated demosomes, no longer attached to the keratin filaments (Figure 8B) in the experimental PPD. At higher magnification, cell membrane ruptures and free desmosomes could be seen (Figure 9).

### DISCUSSIONS

Animal models are used in experimental studies on phototoxic dermatoses<sup>[36-40]</sup>, including PPD<sup>[41-43]</sup>, which could be successfully reproduced in rats.

PPD was reproduced in the experimental model using only the lemon peel juice, in accordance the results obtained with the experimental studies on humans<sup>[32]</sup> and consistent with the findings of

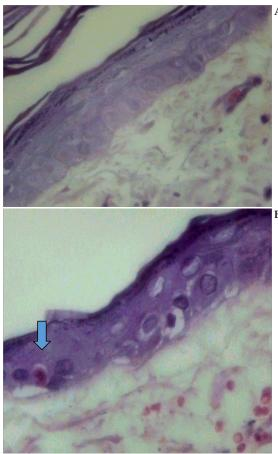

Figure 5 Light Microscopy. A: Control area exposed only to sunlight after 24 hours: epidermis with no significant changes. B: Induced PPD after 24 hours: keratinocyte necrosis (arrow) and vacuolization (HE 400×).

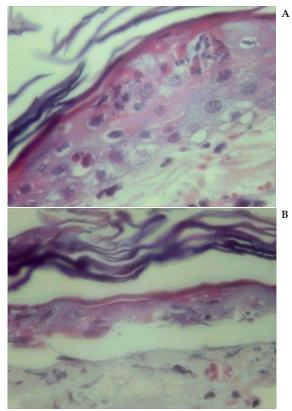

Figure 6 Light microscopy. Induced PPD after 48 hours. A: Confluent cytoplasmatic vacuolization and epidermal necrosis. B: subepithelial blister formation (HE 400×).

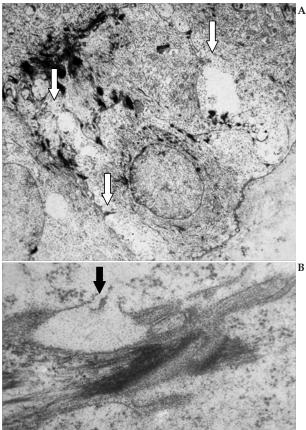

**Figure 7** Transmission electron microscopy immediately after the experimental induction of PPD. A: Basal keratinocyte with vacuolization (arrows) (×6.000). B: Detail showing cell membrane rupture (arrow) (× 40.000).

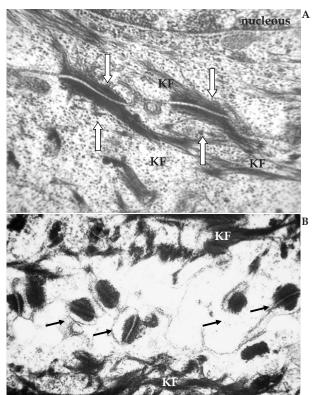

**Figure 8** Transmission electron microscopy. Normal desmosomes in control-rats with insertion of keratin filaments (KF) in the desmosomal plaques (arrows) (× 43.400). Vacuolization of the intercellular spaces with disperse desmosomes (arrows), with loss of keratin filament insertion (KF), 1 hour after the experimental induction (× 35.000).

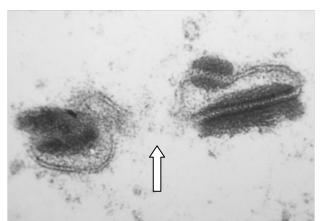

Figure 9 Transmission electron microscopy 2 hours after the PPD experimental induction. Detail of desmosomal lesion without contact with keratin filaments and discontinuity of cell membrane (arrow) (× 47.800).

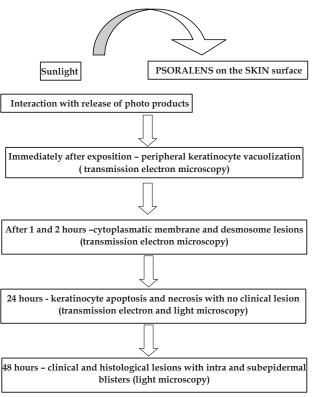

Figure 10 Schematic chronological evolution of phytophotodermatitis.

another study, in which the psoralens in the lemon peel were found in concentrations 13 to 182 higher than in the fruit juice<sup>[44]</sup>.

In the first hours after the experimental induction of PPD, the histological and clinical evaluation showed the epidermis to be normal. Epidermal necrosis was detected at 24 hours and they progressed to intra and subepidermal blistering in 48 hours. Although the histological aspect showed to be normal before 24 hours, lesions became visible some hours later. This is in agreement with knowledge on cell death and apoptosis. It is known that there is an interval between the harmful stimulus and the morphological manifestation of the injured or dead cell, also seen with some drug reactions. In vitro cell culture models used in experimental studies have also induced cell apoptosis with exposure to psoralens and ultraviolet  $A^{[6]}$ .

With transmission electron microscopy, which can detect early changes, it was possible to immediately identify peripheral

keratinocyte vacuolization and membrane lesions.

One to two hours after the experimental procedure, lesions become quite evident showing membrane ruptures and desmosomal degeneration. Desmosomes were seen to be rounded with the cell membrane folded over the plaques. These changes progressed to apoptosis and blisters. Figure 10 shows the chronological evolution of microscopic and clinical findings in experimental PPD. Although the use of animal models show limitations, it is possible to demonstrate lesions to the membrane, cytoskeleton, desmosomes, which lead to cell death.

These informations not only account for part of the PPD pathogenic phenomena, but could be used in understanding the use of photodynamic therapy<sup>[45,46]</sup>, in which lesions of epithelial origin are destroyed, considering the principle of interaction between photoactive substances and light sources.

### CONFLICT OF INTERESTS

The authors declare that they do not have conflict of interests.

#### REFERENCES

- Stoner JG, Rasmussen JE. Plant dermatitis. J Am AcadDermatol 1983; 9: 1-15.
- 2 Mantle D, Gok MA, Lennard TW. Adverse and beneficial effects of plant extracts on skin and skin disorders. *Adverse Drug React Toxicol Rev* 2001; 20: 89-103.
- 3 Haddad Junior, V. Skin manifestations caused by Brazilian traumatic, allergenic, and venomous plants: main species, therapeutic and preventive measures. *J Venom Anim Toxins Incl Trop Dis* 2004; **10(3)**: 199-206.
- 4 Diógenes MJN, Matos FJA. Dermatite de Contato por Plantas. *AnBras Dermatol* 1999 **74**: 629-634.
- 5 Padilla HC. Fitofotodermatitis. Algunos aspectos fotobiológicos de lospsoralenes. *Med Cut ILA* 1988; **16**: 267-72.
- 6 Viola, G; Salvador, A; Vedaldi, et al. Differentiation and Apoptosis in UVA-Irradiated Cells Treated with Furocoumarin Derivatives. Natural Compounds and Their Role in Apoptotic Cell Signaling Pathways: Ann NY Acad. Sci 2009; 1171: 334-344.
- 7 Elpern DJ, Mitchell JC. Phytophotodermatitis from mokihana fruits (Peleaanisata H. Mann, fam. Rutaceae) in Hawaiian lei. *Contact Dermatitis* 1984; 10: 224-6.
- 8 Eickhorst K, Deleo V, CsapossJ.Rue the Herb: Rutagraveolens-Associated Phytophototoxicity. *Dermatitis* 2007; 18: 52-5.
- 9 Coffman K, Boyce WT, Hansen RC. Phytophotodermatitis simulating child abuse. *Am J Dis Child* 1985; **139**: 239-40.
- 10 Berkley SF, Hightower AW, Beier RC, et al. Dermatitis in grocery workers associated with high natural concentrations of furanocoumarins in celery. Ann Intern Med 1986; 105: 351-5.
- 11 Seligman PJ, Mathias CG, O'Malley MA, et al. Phytophotodermatitis from celery among grocery store workers. Arch Dermatol 1987; 123: 1478-82.
- 12 Burnett JW, Horn TD, Mercado F, Niebyl PH. Phytophotodermatitis mimicking jellyfish envenomation. *Acta DermVenereol* 1988; 68: 168-71.
- Egan CL, Sterling G. Phytophotodermatitis: a visit to Margaritaville. *Cutis* 1993; 51: 41-2.
- 14 Leopold JC, Tunnessen WW Jr. Picture of the month. Phytophotodermatitis. Am J Dis Child 1993; 147: 311-2.
- 15 Goskowicz MO, Friedlander SF, Eichenfield LF. Endemic "lime" disease: phytophotodermatitis in San Diego County. *Pediatrics* 1994; **93**: 828-30.
- 16 Tunget CL, Turchen SG, Manoguerra AS, Clark RF, Pudoff DE. Sunlight and the plant: a toxic combination: severe phytophotodermatitis from Cneoridiumdumosum. *Cutis* 1994; 54: 400-2.
- 17 Webb JM, Brooke P. Blistering of the hands and forearms. Phyto-

photodermatitis. Arch Dermatol 1995; 131: 834-5, 837-8.

- 18 Weber IC, Davis CP, Greeson DM. Phytophotodermatitis: the other "lime" disease. J Emerg Med 1999; 17: 235-7.
- 19 Ahmed I, Charles-Holmes R. Phytophotodermatitis mimicking superficial lymphangitis. *Br J Dermatol* 1999; **140**: 737-8.
- 20 Bergeson PS, Weiss JC. Picture of the month. Phytophotodermatitis. Arch PediatrAdolesc Med 2000; 154: 201-2.
- 21 Solis RR, Dotson DA, Trizna Z. Phytophotodermatitis: a sometimes difficultdiagnosis. *Arch Fam Med* 2000; 9: 1195-6.
- 22 Wagner AM, Wu JJ, Hansen RC, Nigg HN, Beiere RC. Bullous phytophotodermatitis associated with high natural concentrations of furanocoumarins in limes. *Am J Contact Dermat* 2002; **13**: 10-4.
- 23 Izumi AK, Dawson KL. Zabonphytophotodermatitis: first case reports due to Citrus maxima. *J Am Acad Dermatol* 2002; 46: S146-7.
- 24 Bollero D, Stella M, Rivolin A, Cassano P, Risso D, Vanzetti M. Fig leaf tanning lotion and sun-related burns: case reports. *Burns* 2001; 27: 777-9.
- 25 Bassioukas K, Stergiopoulou C, Hatzis J. Erythrodermicphytophotodermatitis after application of aqueous fig-leaf extract as an artificial suntan promoter and sunbathing. *Contact Dermatitis* 2004; 51: 94-5.
- 26 Griffiths IB, Douglas RG.Phytophotodermatitis in pigs exposed to parsley (Petroselinum crispum). *Vet Rec* 2000; **146**: 73-4.
- 27 de Almeida Jr HL, Jorge VM. The many faces of phytophotodermatitis. *Dermatology Online Journal* 2006; **12(7)**: 8
- 28 Drijkoningen M, Wolf-Peeters C, Roelandts R, Loncke J, Desmet V. A morphological and immunohistochemical study of phytophotodermatitis-like bullae induced by PUVA. *Photodermatology* 1986; 3: 199-201.
- 29 Lever WF, Schaumburg-Lever G. Histopathology of the skin. Philadelphia: JB Lippincott Company, 7th ed, 1990: 286.
- 30 Barnhill RL. Textbook of Dermatopathology. New York: Mc-Graw-Hill, 1st ed, 1998: 274-275.
- 31 Fergurson J. Drug and Chemical Photosensitivity. In: Hauk JLM. Photodermatology. 1st Edition, 1999, Arnold-Hadler Headline Group, London, pp 155-69.
- 32 Martins EC, Tomimori PK, Sampaio SAP. Fitofotodermatose experimental pelo limão Taiti. *Med Cut ILA* 1974; 5: 441-446.
- 33 SuhonenR.Phytophotodermatitis: an experimental study using the chamber method. *Contact Dermatitis* 1977; **3**: 127-32.
- 34 Kavli G, Midelfart GV, Haugsbo S, Prytz JO. Phototoxicity of Heracleumlaciniatum. Case reports and experimental studies. *Contact Dermatitis* 1983; 9: 27-32.
- 35 Kavli G, Volden G, Midelfart K, Krokan H, Prytz JO, Haugsbo S. In vivo and in vitro phototoxicity of different parts of Heracleumlaciniatum. *Contact Dermatitis* 1983; 9: 269-73.
- 36 Sasaki T, Shimizu H, Tokuyama S. Antigenic characterization in ampiroxicam-induced photosensitivity using an in vivo model of contact hypersensitivity. *J Dermatol Sci* 1999; 21: 170-5.
- 37 Selvaag E, Thune P. Phototoxicity to sulphonamide-derived oral antidiabetics and diuretics: investigations in hairless mice. *Photodermatol Photoimmunol Photomed* 1997; 13: 4-8.
- 38 Gerberick GF, Ryan CA. Use of UVB and UVA to induce and elicit contact photoallergy in the mouse. *Photodermatol Photoimmunol Photomed.* 1990; 7: 13-9.
- 39 Giudici PA, Maguire HC Jr. Experimental photoallergy to systemic drugs. J Invest Dermatol. 1985; 85: 207-11.
- 40 Maguire Jr. HC, Kaidbey K. Experimental photoallergic contact dermatitis: a mouse model. *J Invest Dermatol.* 1982; 79: 147-52.
- 41 Gonçalves NEL, de Almeida Jr. HL,Hallal EC, Amado M. Experimental phytophotodermatitis. *Photodermatol Photoimmunol Photomed* 2005; 21: 318-21.
- 42 Jorge VM, de Almeida HL Jr, Amado M. Serial light microscopy of experimental phytophotodermatitis in animal model. *J Cutan-Pathol.* 2009 Mar; **36(3)**: 338-41

- 43 Almeida HL Jr, Sotto MN, Castro LA, Rocha NM. Transmission electron microscopy of the preclinical phase of experimental phytophotodermatitis. *Clinics (Sao Paulo)*. 2008 Jun; **63(3)**: 371-4.
- 44 Nigg HN, Nordby HE, Beier RC, Dillman A, Macias C, Hansen RC. Phototoxic coumarins in limes. *Food Chem Toxicol.* 1993; 31: 331-5.
- 45 Gold MH. Introduction to photodynamic therapy: early experi-

ence. Dermatol Clin 2007; 25: 1-4.

46 Taub AF. Photodynamic therapy: other uses. *Dermatol Clin* 2007; 25: 101-9

**Peer reviewer:** Stephen Chu-Sung Hu, Attending physician, Department of Dermatology, Kaohsiung Medical University Hospital, Taiwan.