

13th SafePork 2019

ONE HEALTH - Tear down interdisciplinary walls

BERLIN | GERMANY 26-29 AUGUST 2019







PROCEEDINGS

lable 2: Identification of mycobacterium species by swine production farms as a function of the state of origin									
State of origin	МАН	Mycobacterium spp.	M. bovis	Negative	Number of samples				
Goiás	01(10.00)	0 (0.00)	0 (0.00)	09 (90.00)	10				
Minas Gerais	13 (18.06)	11 (15.28)	0 (0.00)	48 (66.67)	72				
Mato Grosso do Sul	0 (0.00)	0 (0.00)	0 (0.00)	03 (100.00)	03				
Mato Grosso	0 (0.00)	0 (0.00)	0 (0.00)	4 (100.00)	04				
Paraná	17 (31.48)	06 (11.11)	0 (0.00)	31 (57.41)	54				
Rio Grande do Sul	15 (28.30)	06 (11.32)	02 (3.77)	30 (56.60)	53				
Santa Catarina	42 (24.85)	05 (2.96)	0 (0.00)	122 (72.19)	169				
São Paulo	09 (27.27)	0 (0.00)	0 (0.00)	24 (72.73)	33				

and the lymph nodes that showed histopathological lesions of granulomatous lymphadenitis. The present study shows a high prevalence of MAH causing GL in Brazilian farms, confirming this subspecies as the most prevalent in the swine population as it has been described in other countries. The hypothesis of fecal-oral transmission between animals may justify the permanence and prevalence of MAH subspecies in pig farms. The two samples that were positive for M. bovis were collected at the same slaughterhouse, but they were from different farms, located in different towns. Both of farms raise pigs and dairy cattle. Anyway the source of the infection was not defined. Nevertheless, due to the disease prevalence in pigs and differences in zoonotic potential between the etiological agents, lesions of porcine granulomatous lymphadenitis should be considered in the definitions of the exams performed by the SFI.

Andestein A et al (2014) Novel insights into transmission routes of Mycobacterium avium in pigs and possible implications for human health. Veterinary Research, vol. 45. Coldebella A. et al. (2017) Reports of Brazilian Federal

Meat Inspection System in swine slaughterhouses. In: 12th International Symposium on the Epidemiology and Control of Biological, Chemical and Physical Hazards in Pigs and Pork - Proceedings Book, Foz do Iguaçu, august 21-24, 2017, p.251-254. Guerrero C. et al. (1995) A novel insertion element

from Mycobacterium avium, ISI245, is a specific target for analysis of strain relatedness. Journal of Clinical Microbiology, vol. 33, p. 304-7.

Moravkova M. et al. (2008) Strategy for the detection and differentiation of Mycobacterium avium species

in isolates and havily infected tissues. Research in Veterinary Science, vol. 85, p. 257-264.

Sales M.L. et al. (2014) Evaluation of molecular the diagnosis of Mycobacterium bovis.

Folia Microbiologica, vol. 59, p. 433-438. Takewaki S. *et al.* (1993) Genus-specific polymerase chain reaction for the mycobacterial dnaJ gene and Species-specific oligonucleotide probes. Journal of Clinical Microbiology, vol. 31, p.446-50.

Van Embden J.D. et al. (1993) Strain identification

of Mycobacterium tuberculosis by DNA fingerprinting: recommendations for a standardized methodology. Journal of clinical microbiology, vol. 31, p. 406 World Organization For Animal Health (OIE). (2018).

- Terrestrial Animal Health Code, Online version, OIE, Paris. Available in: < http://www.oie.int/ standard-setting/terrestrial-manual/access-online/>

PROCEEDINGS

Pathologic diagnosis of zoonotic parasitosis in slaughter pigs in Brazil

Morés M.A.Z.1, Morés N.1, Albuquerque E.R.2,

Embrana Suínos e Aves Concórdia Brazil Ministério da Agricultura e Abatecimento, Departamento de Inspeção de Produtos de Origem Animal, Brasília, Brazil

Introduction

Brazil is the fourth largest swine producer and pork exporter in the world, the slaughter under the federal meat inspection service achieved 37 million pigs in 2017 (https://sidra.ibge.gov.br). Brazilian meat inspection system is under a modernization process and new procedures are just standardized and regulated for pigs reared in farms submitted to health animal service rules. In order to supply the risk analysis for meat inspection modernization. several studies on zoonotic hazards were conducted in Brazil last years. This one was focused on zoonotic parasitosis once that in sanitary post mortem examination, the inspectors can identify lesions compatible with cysticercosis (Satyaprakash et al., 2018), hydatidosis (De La Rue, sarcosporidiosis (Zainalabidin, et al., 2017).

Cysticercosis is caused by metacestodes of *Taenia* solium. Primarily, cysticercosis is an infection of pigs that act as an intermediate host of T. solium. Pigs are infected by ingestion of contaminated water, soil or feed with the eggs of *Taenia solium* expelled from tapeworm carriers. The eggs develop into cysticerci in various organs and musculature causing porcine cysticercosis characterized by small round whitish viscous cyst (7 to 15 mm), located mainly in the lingual muscles, masseters, heart and diaphragm (Satyaprakash et al. 2018).

Cystic echinococcosis is a zoonotic disease caused by the genus *Echinococcus* (Cestoda: Taeniidae). Pigs are considered important intermediate hosts of the larval stage by eggs ingestion from contaminated environment with feces of definitive host. The intermediated host develops hydatid cysts in the liver and the parasite cycle can be complete if definitive host ingest this organ without a heat treatment (De La Rue, 2008).

Sarcosporidiosis is a disease caused by cyst forming coccidian, namely, Sarcocystis spp. Pigs can be infected when consuming food contaminated with fecal material of carnivores containing the sporocysts of Sarcocystis spp. The whitish filamentous, spindleshaped, rice-grain-like, macrocyst-forming sarcocyst has been observed in the muscles of pigs, mainly in the heart, tongue and diaphragm (Zainalabidin, et al., 2017). The aim of this study was to validate the macroscopic diagnosis of these lesions detected by veterinary inspection service using histopathology analysis.

Material and Methods

From May 2017 to May 2018 was performed a prospective study with the collaboration of federal meat inspectors, which were asked to collect all lesions suspected of cysticercosis, hydatidosis and sarcosporidiosis found during routine of meat inspection. These samples were sent to animal pathology laboratory of Embrapa Swine and Poultry Research Center. It was analyzed a total of 361 samples, 296 were muscle samples suspected of sarcosporidiosis, 64 cystic livers suspected of hydatidosis and 1 heart sample suspected of cysticercosis. The tissue samples were collected in 10% buffered formalin and sent to the laboratory for processing by the routine histopathology technique.

In 34 (53.1%) liver samples, Cysticercus tenuicollis, the larval form of *Taenia hydatigena*, was identified. The macroscopic characteristics of these lesions were single or multiple cysts, colorless fluid, thin membrane and a cephalic invagination corresponding to the scolex (Figure 1A). In the histopathology analysis it was observed that the cysts have a membrane that invaginates in only one scolex (Figure 1B), which has suckers and many hooks. In the other 30 liver samples, there were no parasites inside the cysts and it was not possible to identify the cause of the lesions. Echinococcus spp. was not identified. No sarcosporidiosis suspect lesion was found in the finishing pigs. All muscle samples analyzed were from culling sows. In 163 (55%) of these samples, granulomatous myositis (Figure 1C) compatible with Sarcosporidium spp. infection was observed. Intact sarcocysts were also observed in some of these samples (Figure 1D). No parasitic lesion was identified in the remaining 45% of the samples. Histopathology was not conclusive in the heart sample suspected of Cysticerccus spp. infection. The histologic lesion consisted of a circumscribed area of granulomatous inflammation on the surface of the myocardium.

Discussion and Conclusion

The reports of Brazilian Federal Meat Inspection in swine slaughterhouses (Coldebella et al., 2017), have shown results of carcass condemnation and trimming data on more than 97 million pigs slaughtered between 2012 and 2014.The zoonosis injuries condemnations/trimming were reported in very low frequency. Among the total of organs and carcass inspected cysticercosis was registered in 0.00092%, sarcosporidiosis in 0.00051% of the cases.

146 | SafePork 2019 SafePork 2019 | 147

PROCEEDINGS

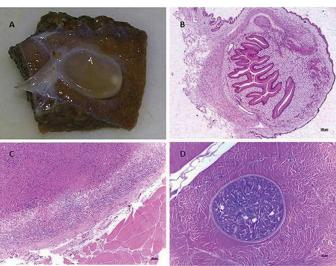

Photo 1: A- C. tenuicollis/liver; B- C. tenuicollis scolex; C- myositis/Sarcocystis; D- sarcocyst/tongue

The hydatidosis frequency was not noteworthy. The results show that most of cystic livers found in finisher pigs was related with Cysticercus tenuicollis infection, a non-zoonotic parasite. Pigs can be intermediate hosts of Taenia hydatigena (Monteiro et al., 2015). Pigs can be infected by coming in contact with feces of canids or felines contaminated with the infecting eggs (Rojas et al, 2018). Even though this parasite is not a threat for consumers, it is a critical indicator of biosecurity failure in pig farms. This information should be provided to field professionals to improve farm biosecurity procedures.

Sarcosporidiosis was not identified in finishing pigs, but was a prevalent infection in culling sows, probably due to the longer life cycle of these animals. The results show the importance of the carcasses inspection in culling sows, owing to the zoonotic potential of the disease.

Cysticercosis seems not to be a problem in Brazilian swine industry, since just one suspect lesion was detected in about 37 million slaughtered pigs. All these results are useful for meat inspection modernization based on risk analysis.

Pafarancas

Coldebella, A. et al. (2017): Reports of Brazilian Federal Meat Inspection System in Swine Slaughterhouses. 12th Intern. Symp. on the Epidem. and Cont. of Biol., Chem. and Phys. Hazards in Pigs and Pork Foz do Junacu. - Brazil August 21-24.

Juaqu - Brazil August 21-24. De la Rue M.L. (2008): Cystic echinococcosis in southern Brazil. Rev Inst Med Trop Sao Paulo, 50(1), 53-56.

Monteiro, D. U. et al. (2015): Echinococcus granulosus sensu lato and Taenia hydatigena in pig in Southern Brazil, Braz. J. Vet. Parasitol., 24 (2), 227 - 229. Rojas, G. et al. (2018): Taenia hydatigena en cerdo procedente de uma zona rural del Estado Yaracuy, Venezuela, Saber, Universidad de Oriente, Venezuela, 30. 636-641.

Satyaprakash, K, et al. (2018): Pathological and molecular identification of porcine cysticercosis in Maharashtra, India, Acta Parasitologica, 63(4), 784-790. Zainalabidin, F. A., et al. (2017): Prevalence of Muscular Sarcosporidiosis in Slaughtered Domestic Pigs in Perak, Peninsular Malaysia, Tropical Life Sciences Research, 28(1), 161-166.

PROCEEDINGS

P17

Colostrum supply of suckling piglets and Salmonella seroprevalence in piglet rearing - Is there an relationship?

Schulte zu Sundern A.¹, Holling C.², Rohn K.³, Schulte-Wuelwer J.⁴, Deermann A.⁴, Visscher C.¹
"University of Veterinary Medicine Hannover, Institute for Animal Mutrition, Hannover, Germany, "Chamber of Agriculture Lower Saxony, Swine Health Service, Oldenburg, Germany, "University of Veterinary Medicine Hannover, Institute for Biometry, Epidemiology and Information Processing (IBEI), Hannover, Germany, "EVI Select GmbH, Meppen, Germany

Introduction

Salmonella are still a problem in pork production. Increasing litter sizes and more newborn piglets with low birth weights at the same time make an adequate colostrum supply more difficult. This study investigated the hypothesis, that modern piglet producing farms with a high farrowing rate and an increased Salmonella prevalence in piglet rearing show a more unfavourable colostrum supply in suckling piglets.

Methods

An association of 250 northern German piglet producing farms has been organizing a voluntary biannual health-status-monitoring on piglets (25 kg BW) since years. The monitoring includes an ELISA for Salmonella antibodies. On basis of these data 12 Salmonella-conspicuous and 12 Salmonella-inconspicuous farms were selected. These were similar in terms of hygiene, herd size and performance. Each farm was visited once 24-48 hours after the main farrowing day. On each farm 4 litters were sampled and 2 light-weight, 2 medium-weight and 2 heavy-weight piglets per litter were weighed and a blood

sample was taken. The blood samples were tested for the colostrum supply by means of the Ig-Immunocritmethod. Furthermore, Salmonella optical density (DD)-values were tested by Herdcheck® Salmonella ELISA (IDEXX Laboratories, Hoofddorp, The Netherlands). Differences between both groups depending on body weight were statistically analysed by using the t-test (level of significance: pc 0.05).

Results

This study provides preliminary evidence that when comparing Salmonella-conspicuous farms, and Salmonella-inconspicuous farms, colostrum supply could be a critical factor to be considered. The fact that there was no difference in the body weight of piglets in both groups suggests that there may be differences in colostrum management. Further studies have to investigate the reasons for the differences in the colostrum supply of light weigh piglets and the impact on the Salmonella seroprevalence at the time of slaughter.

This study was supported by EIP-Agri (Agriculture & Innovation), European Agricultural Fund for Rural Development (Project 276 03 454 035 0521).

Table 1:

	body weight [kg]		immunocrit		Salmonella - OD		
		Salmonella-	Salmonella-	Salmonella-	Salmonella-	Salmonella-	Salmonella-
		inconspicuous	conspicuous	inconspicuous	conspicuous	inconspicuous	conspicuous
		farms	farms	farms	farms	farms	farms
BW category	n	88	96	88	96	88	96
light		1.05	1.05	0.100a	0.087b	35.85	36.18
		(±0.25)	(±0.29)	(±0.04)	(±0.04)	(± 38.66)	(± 39.31)
medium		1.38	1.36	0.107	0.098	38.71	37.59
		(±0.25)	(±0.27)	(±0.03)	(±0.03)	(± 40.12)	(± 37.51)
heavy		1.69	1.78	0.114	0.111	43.65	41.77
neavy		(±0.27)	(±0.31)	(±0.03)	(±0.03)	(± 41.88)	(± 38.55)

 $^{^{\}rm a.\,b}\, \rm averages$ differ significantly within a row (p < 0.05)

148 | SafePork 2019 | 149 | SafePork 2019 | 149 | 149 | 149 | 149 | 149 | 149 | 149 | 149 | 149 | 149 | 149 | 149 | 149 | 149 | 149 | 149 | 149 | 149 | 149 | 149 | 149 | 149 | 149 | 149 | 149 | 149 | 149 | 149 | 149 | 149 | 149 | 149 | 149 | 149 | 149 | 149 | 149 | 149 | 149 | 149 | 149 | 149 | 149 | 149 | 149 | 149 | 149 | 149 | 149 | 149 | 149 | 149 | 149 | 149 | 149 | 149 | 149 | 149 | 149 | 149 | 149 | 149 | 149 | 149 | 149 | 149 | 149 | 149 | 149 | 149 | 149 | 149 | 149 | 149 | 149 | 149 | 149 | 149 | 149 | 149 | 149 | 149 | 149 | 149 | 149 | 149 | 149 | 149 | 149 | 149 | 149 | 149 | 149 | 149 | 149 | 149 | 149 | 149 | 149 | 149 | 149 | 149 | 149 | 149 | 149 | 149 | 149 | 149 | 149 | 149 | 149 | 149 | 149 | 149 | 149 | 149 | 149 | 149 | 149 | 149 | 149 | 149 | 149 | 149 | 149 | 149 | 149 | 149 | 149 | 149 | 149 | 149 | 149 | 149 | 149 | 149 | 149 | 149 | 149 | 149 | 149 | 149 | 149 | 149 | 149 | 149 | 149 | 149 | 149 | 149 | 149 | 149 | 149 | 149 | 149 | 149 | 149 | 149 | 149 | 149 | 149 | 149 | 149 | 149 | 149 | 149 | 149 | 149 | 149 | 149 | 149 | 149 | 149 | 149 | 149 | 149 | 149 | 149 | 149 | 149 | 149 | 149 | 149 | 149 | 149 | 149 | 149 | 149 | 149 | 149 | 149 | 149 | 149 | 149 | 149 | 149 | 149 | 149 | 149 | 149 | 149 | 149 | 149 | 149 | 149 | 149 | 149 | 149 | 149 | 149 | 149 | 149 | 149 | 149 | 149 | 149 | 149 | 149 | 149 | 149 | 149 | 149 | 149 | 149 | 149 | 149 | 149 | 149 | 149 | 149 | 149 | 149 | 149 | 149 | 149 | 149 | 149 | 149 | 149 | 149 | 149 | 149 | 149 | 149 | 149 | 149 | 149 | 149 | 149 | 149 | 149 | 149 | 149 | 149 | 149 | 149 | 149 | 149 | 149 | 149 | 149 | 149 | 149 | 149 | 149 | 149 | 149 | 149 | 149 | 149 | 149 | 149 | 149 | 149 | 149 | 149 | 149 | 149 | 149 | 149 | 149 | 149 | 149 | 149 | 149 | 149 | 149 | 149 | 149 | 149 | 149 | 149 | 149 | 149 | 149 | 149 | 149 | 149 | 149 | 149 | 149 | 149 | 149 | 149 | 149 | 149 | 149 | 149 | 149 | 149 | 149 | 149 | 149 | 149 | 149 | 149 | 149 | 149 | 149 | 149 | 149 | 149 | 149 | 149 | 149 | 149 | 149 | 149 | 149 | 149 | 149 | 149 | 149 | 149